Clinica Veterinaria Las Troyas
Img: 7
Anatomy: Tarsus
View: LAT
Lat: RH

Vet Rec:
CACHUREO, MALLEA
Equine
Acq Dt: 3/8/2023
Acq Tm: 6:11 AM

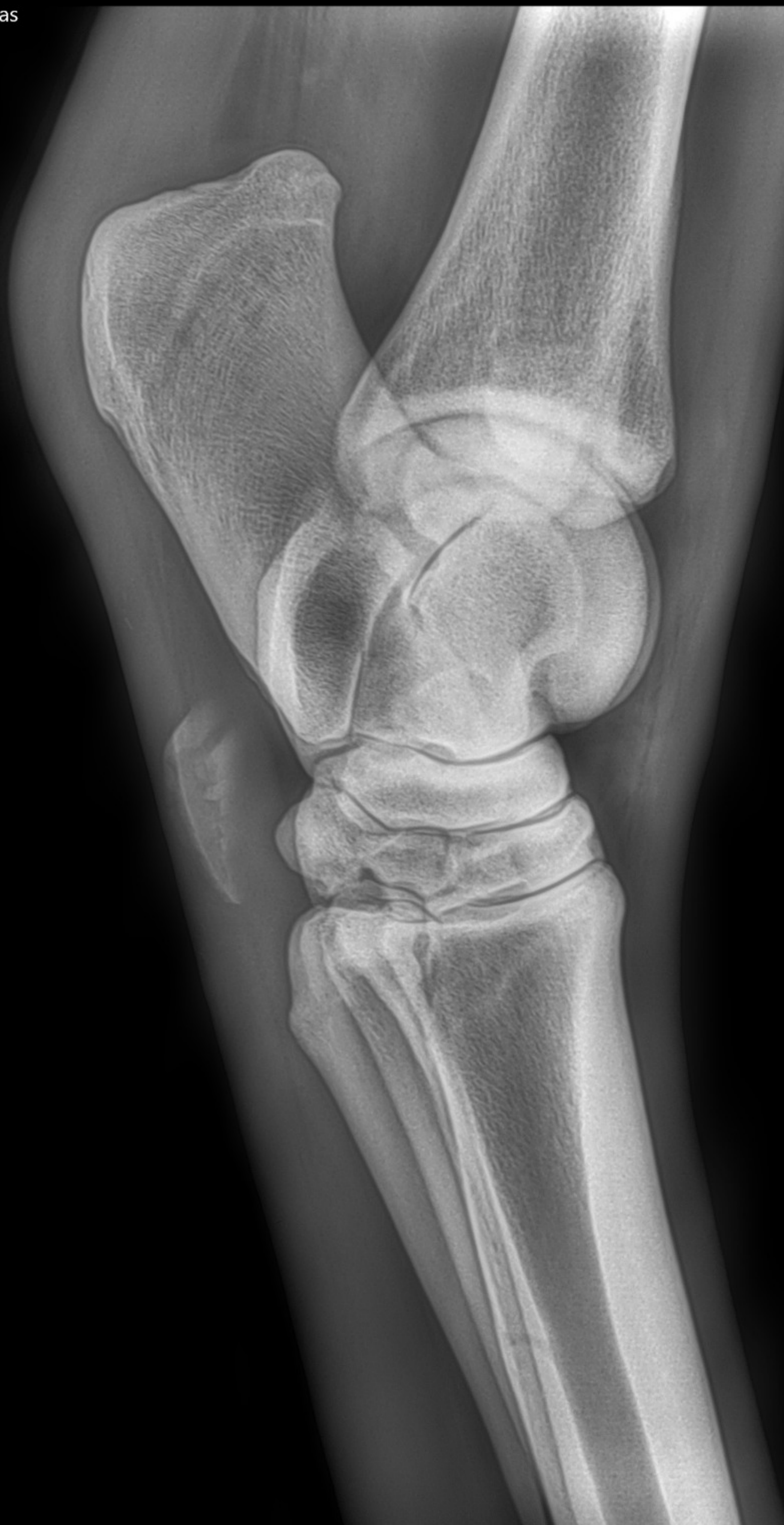

80 kVp 1.6 mAs 15 mA

DX

Clinica Veterinaria Las Troyas
Img: 6
Anatomy: Stifle
View: LAT
Lat: R8

Vet Rec
CACHUREO, MALLEA
Equine
Acq Dt: 3/8/2023
Acq Tm: 6:11 AM



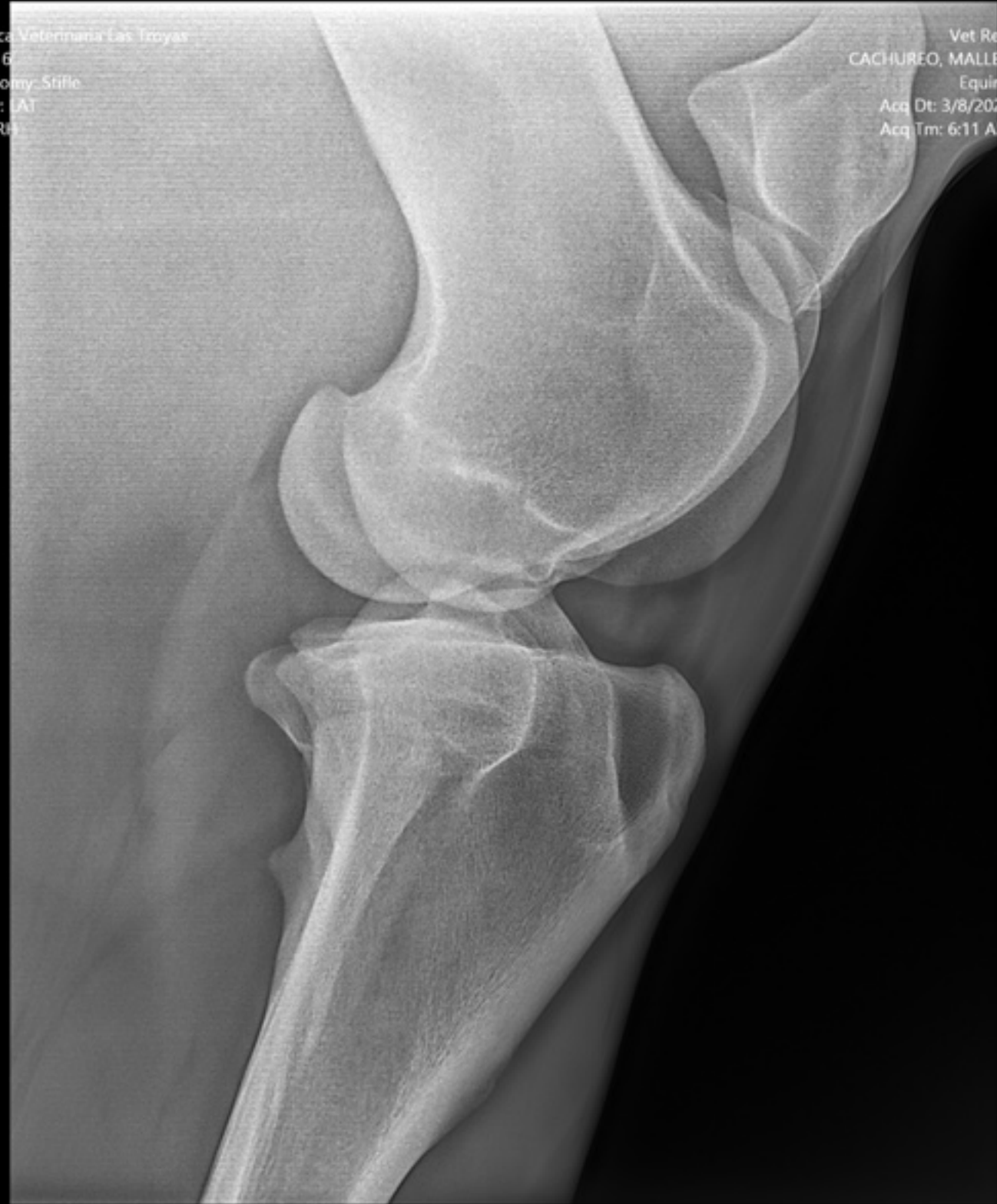

Clinica Veterinaria Las Troyas
Img: 8
Anatomy: Fetlock
View: LAT
Lat: RH

Vet Rec:
CACHUREO, MALLEA
Equine
Acq Dt: 3/8/2023
Acq Tm: 6:12 AM

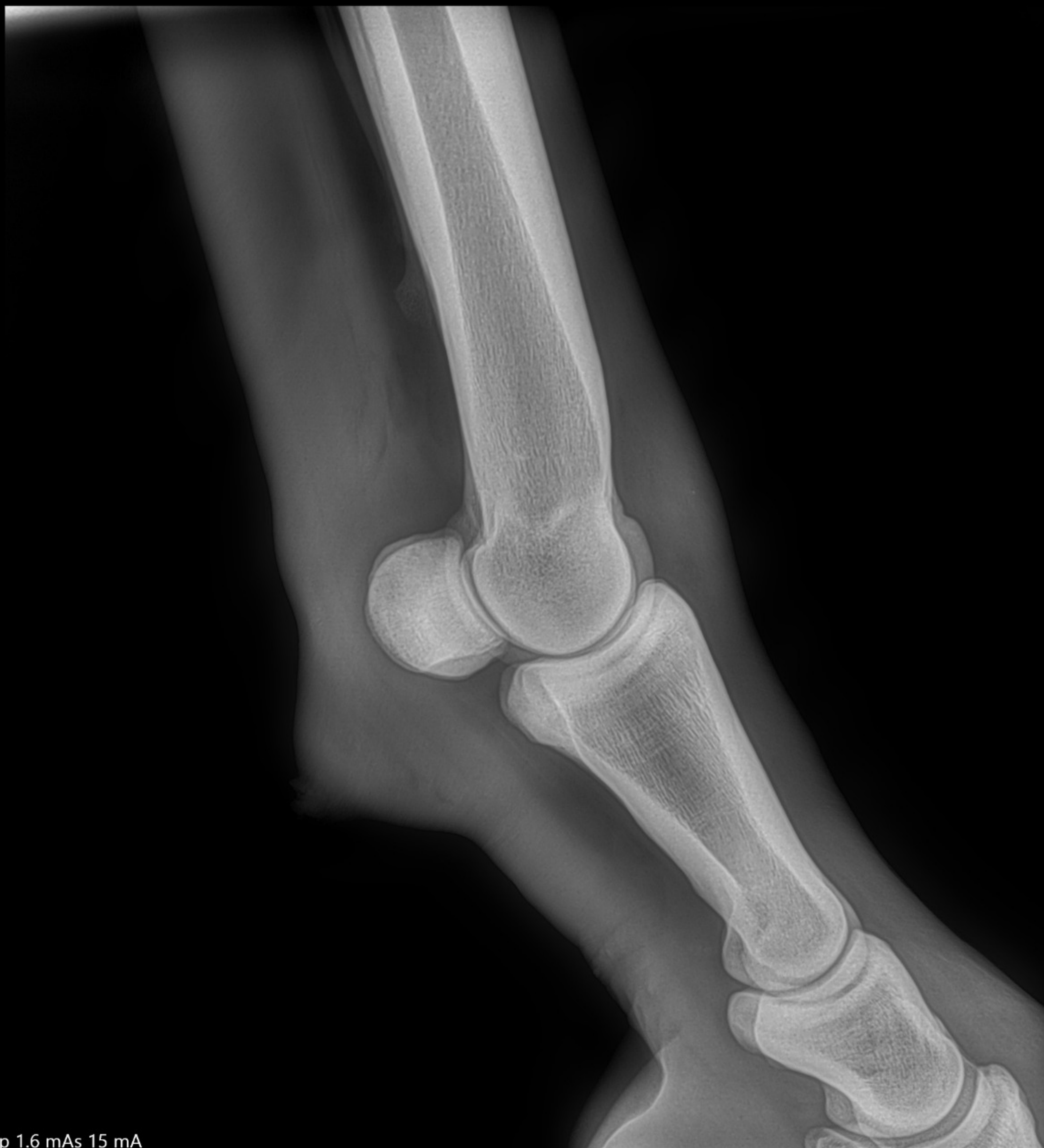

76 kVp 1.6 mAs 15 mA

DX

Clinica Veterinaria Las Troyas
Img: 2
Anatomy: Tarsus
View: LAT
Lat: LH

Vet Rec:
CACHUREO, MALLEA
Equine
Acq Dt: 3/8/2023
Acq Tm: 6:08 AM



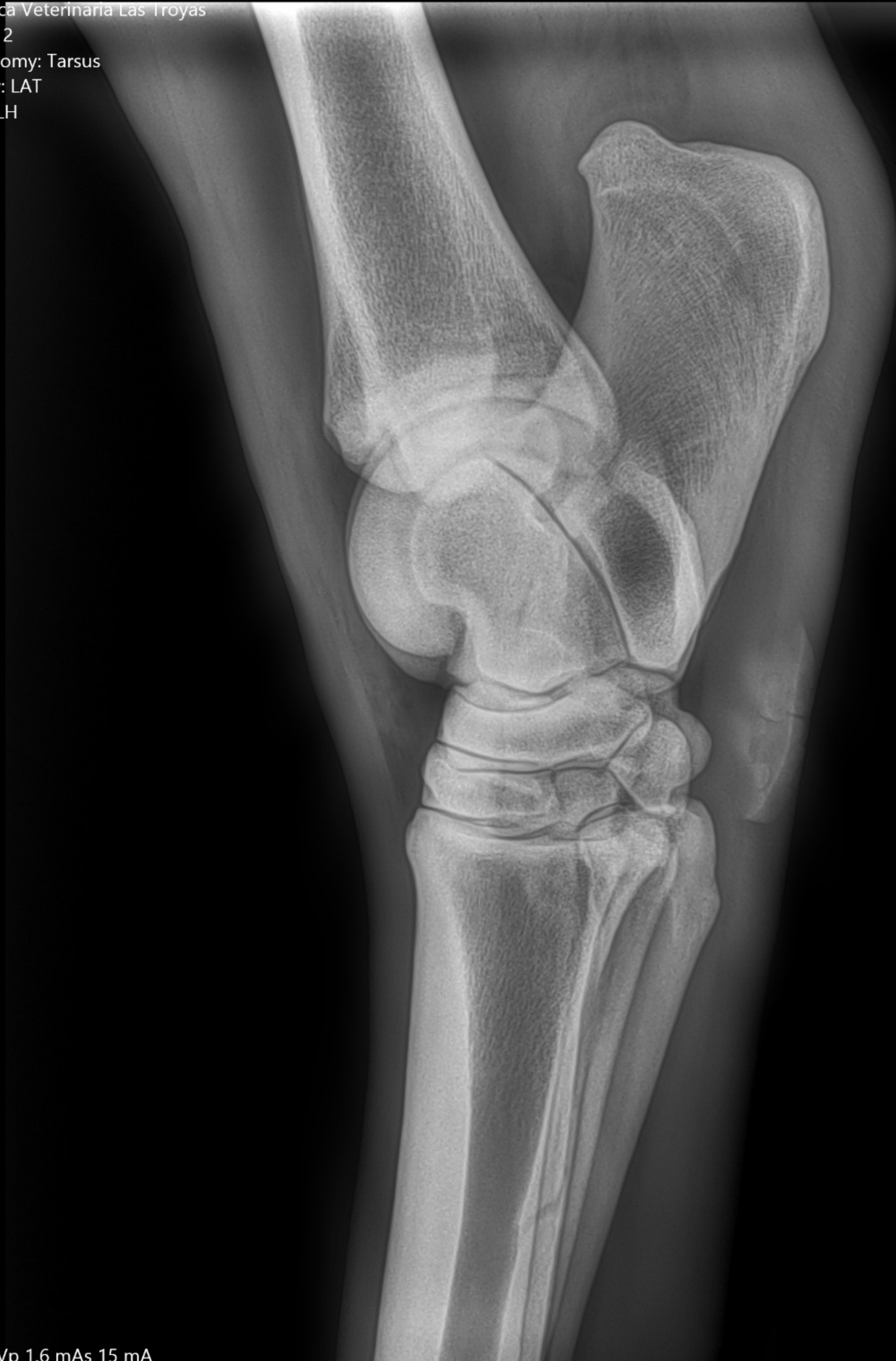

80 kVp 1.6 mAs 15 mA

DX